



GERBER DENTAL GROUP
BURLEIGH HEADS

Abby



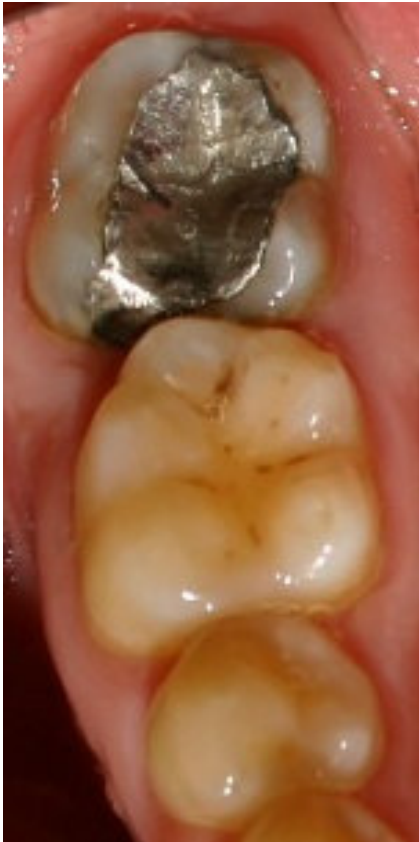

Abby had a very large amalgam filling on one of her lower molar teeth. This tooth was at high risk of fracturing and breaking. The latest technology has enabled Abby to have the old Amalgam filling replaced within one appointment, with a strong ceramic 'cerec' restoration.

